

9

CONGRESO CONJUNTO
AEA - SEROD

9th JOINT AEA-SEROD CONGRESS

MURCIA

1 - 3 DE JUNIO | 2022



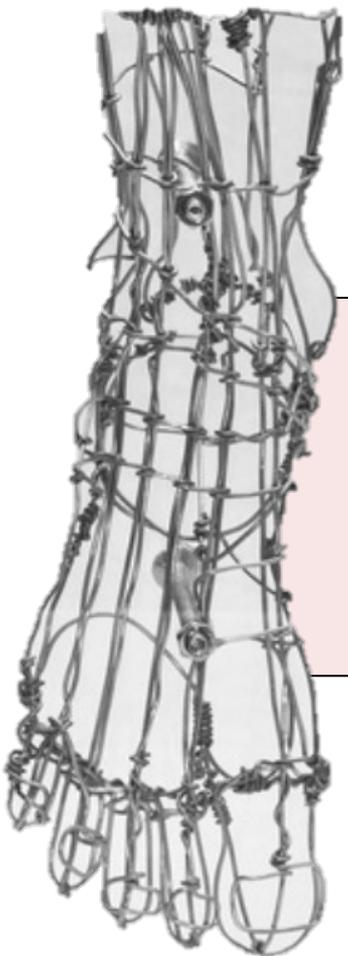

VIDEOTECNICA TENOSCOPIA AQUILES

Daniel Poggio Cano

ARCo.
FOOT & ANKLE
SPECIALISTS





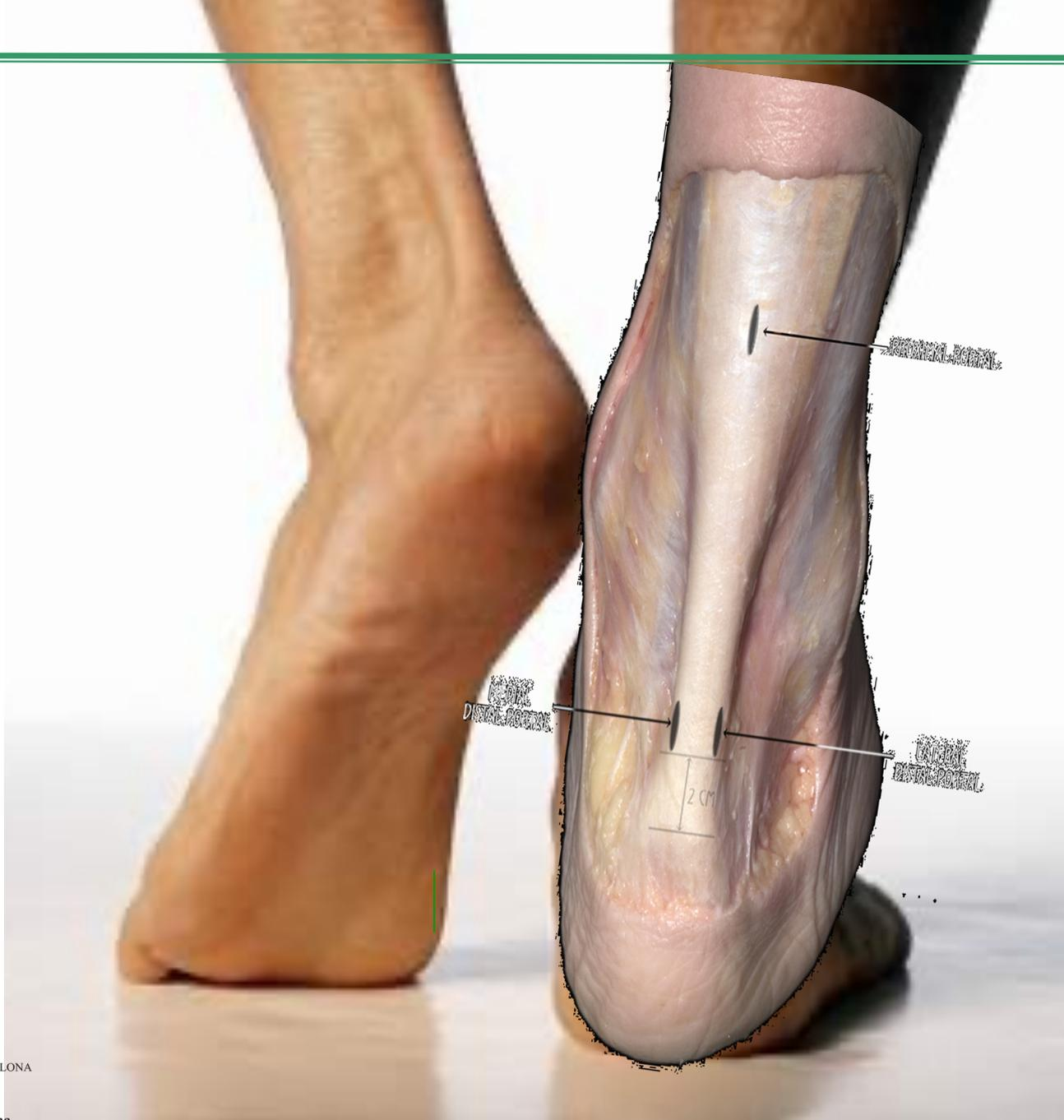

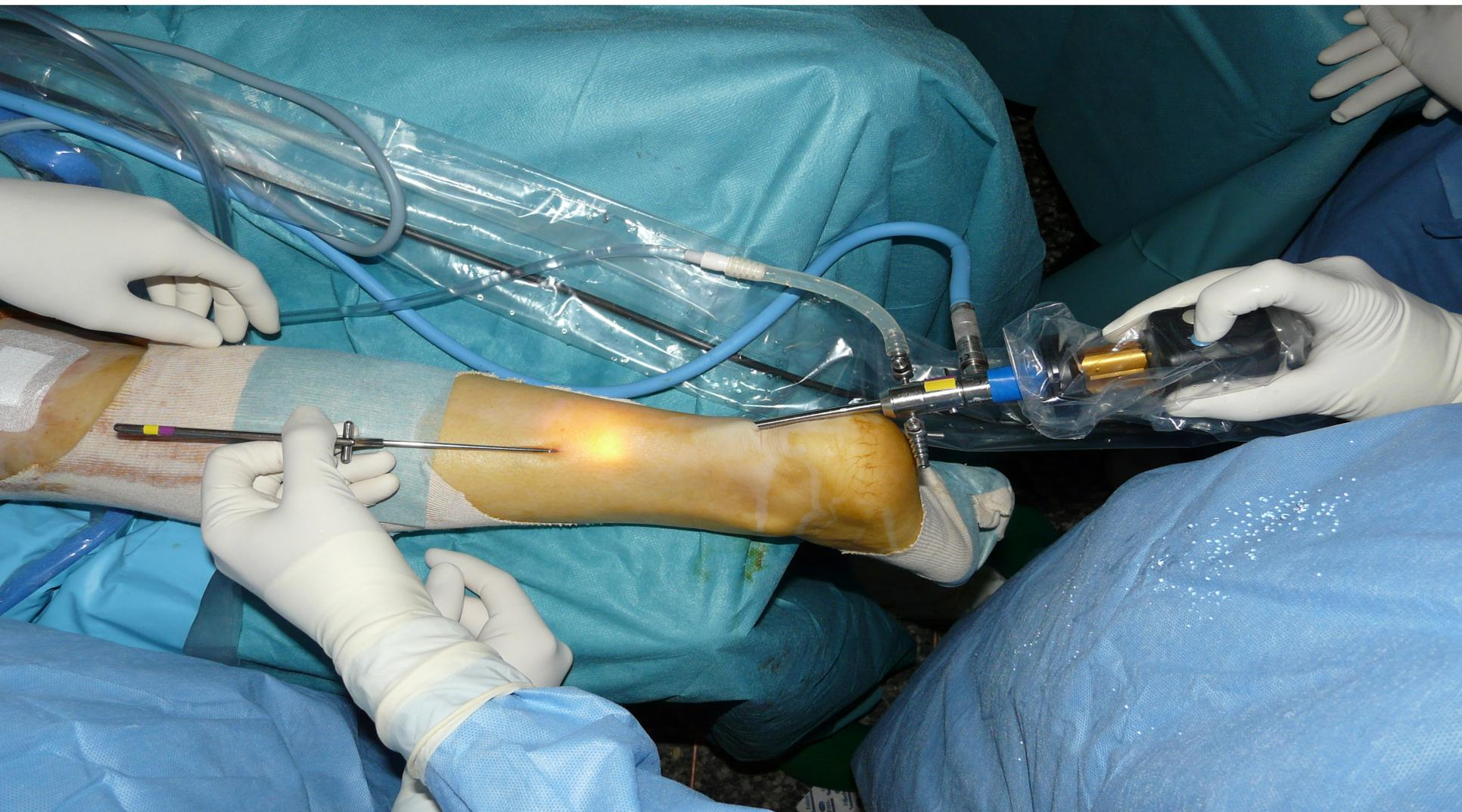

Alteración del
proceso de
curación



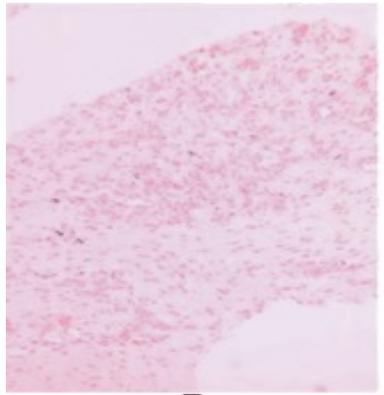

Adhesión y
fibrosis
(miofibroblastos)



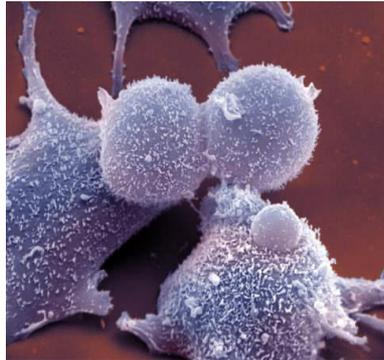

Distintas fases
de adhesión,
neovasos y
inervación



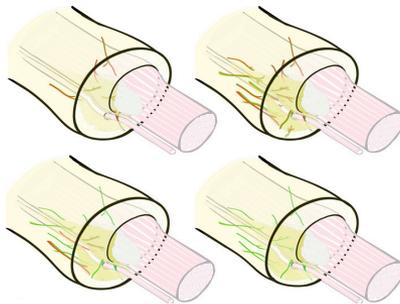

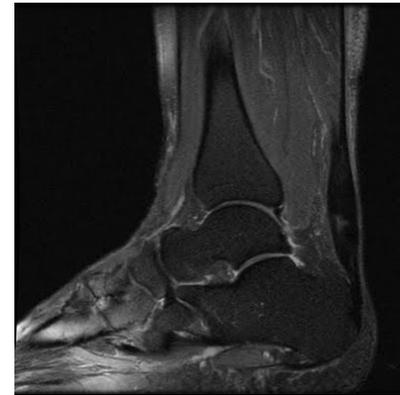

Lesiones
intrasustancia

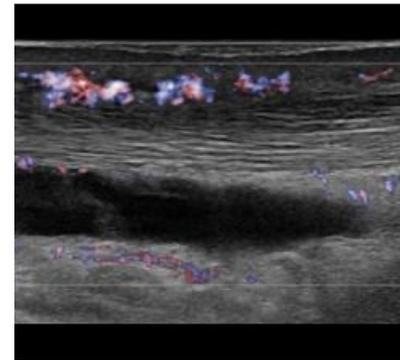

Neo-
vascularización



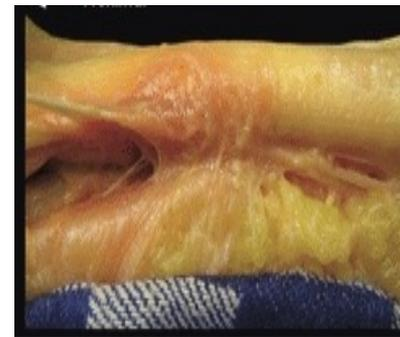

Adhesión
Delgado
Plantar

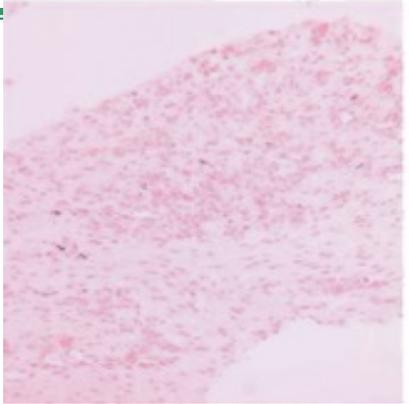

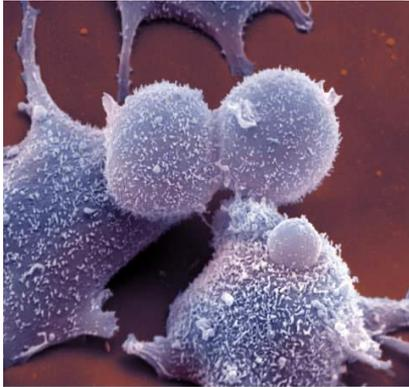

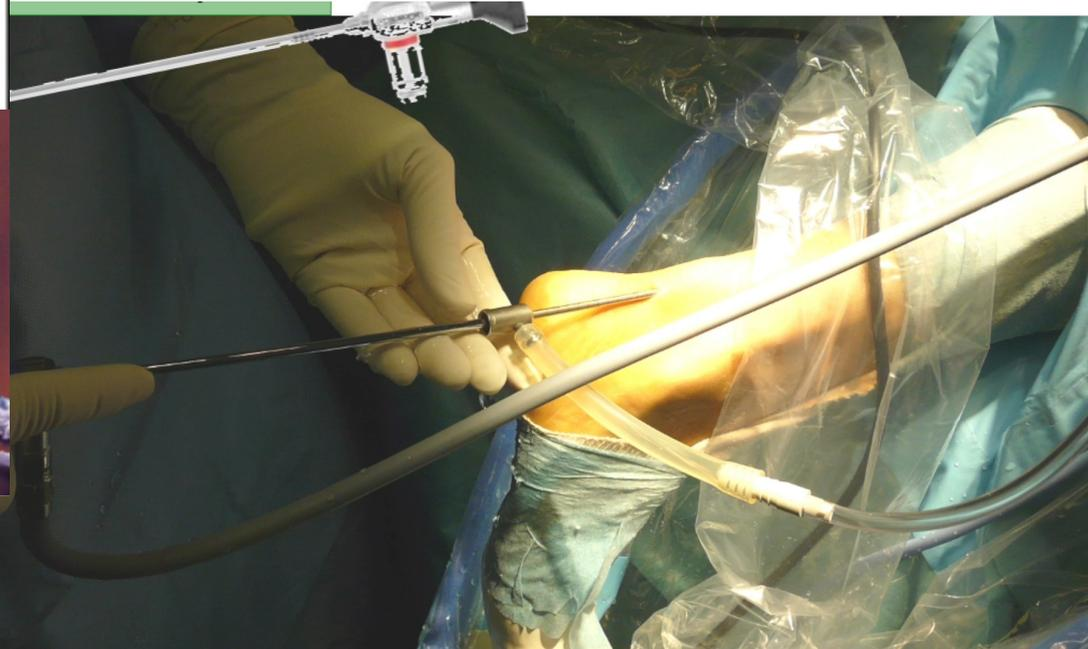

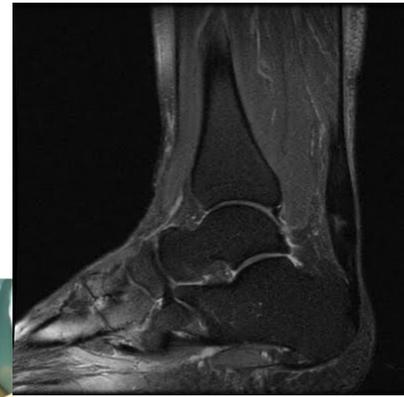

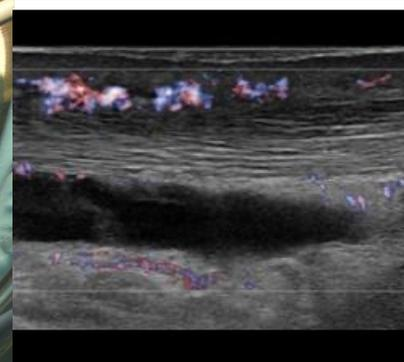

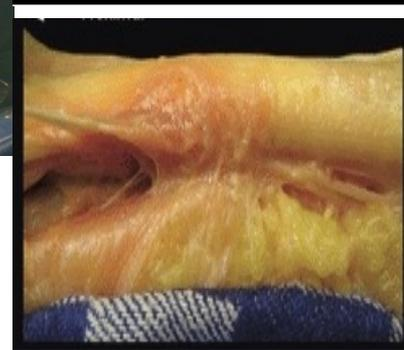

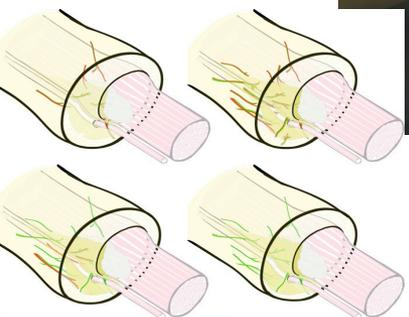

Monográfico de tobillo

Endoscopia de los tendones Aquiles, tibial posterior y peroneos

D. Poggio^{1,2}, M. Monteagudo^{3,4}





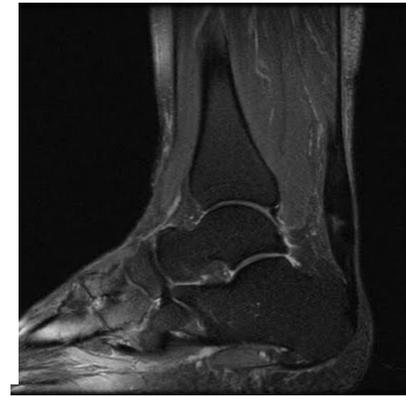

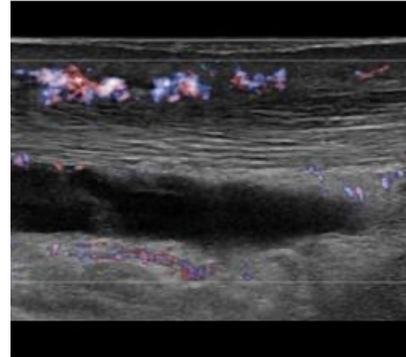

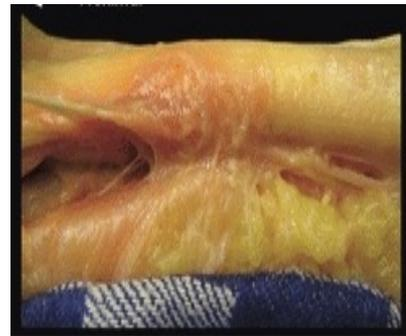

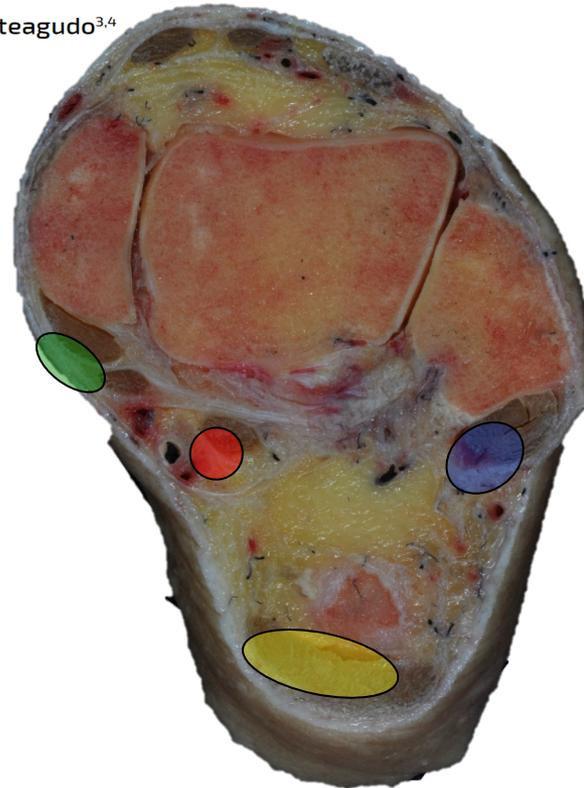

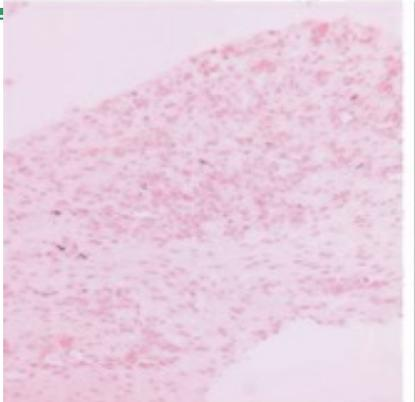

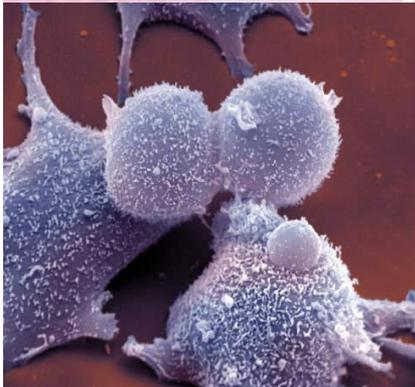

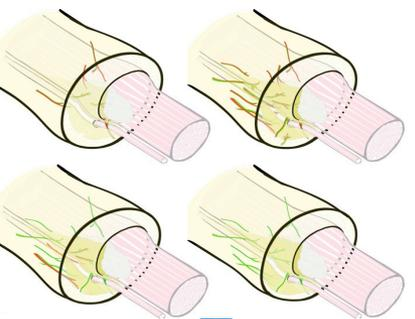

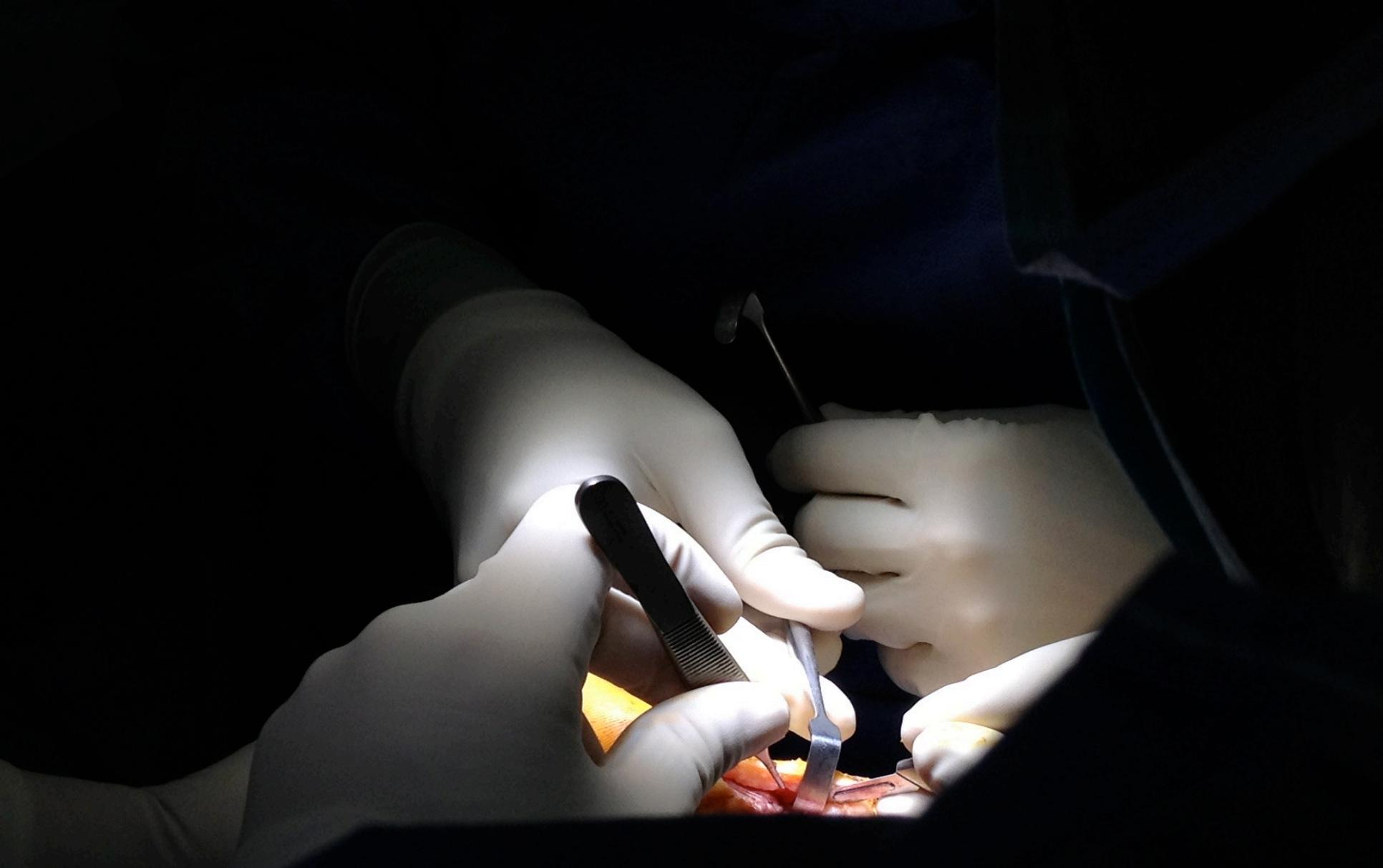

ARCo.
FOOT & ANKLE
SPECIALISTS

dpoggio@clinic.cat